# Cardiovascular manifestations in juvenile-onset Behçet's disease: unusual mode of revelation

Meriem Boumaaz<sup>1</sup>, Iliyasse Asfalou<sup>1</sup>, Ilyas El Kassimi<sup>2\*</sup>, Maha Raissouni<sup>1</sup>, Aatif Benyass<sup>1</sup>, Elmehdi Zbir<sup>1</sup>

## **European Journal of Medical Case Reports**

Volume 5(3):85-88

https://doi.org/10.24911/ejmcr/173-1603820058





OPEN ACCESS: This is an open access article distributed in accordance with the Creative Commons Attribution (CC BY 4.0) license: https://creativecommons.org/licenses/by/4.0/) which permits any use, Share — copy and redistribute the material in any medium or format, Adapt — remix, transform, and build upon the material for any purpose, as long as the authors and the original source are properly cited.

## **ABSTRACT**

**Background:** Behçet's disease is a systemic vasculitis with unusual thrombosis, especially in children. Intracardiac localization is rare. The site of choice is the right ventricle. It may be isolated, but must necessarily seek other vascular attacks, in particular an aneurysmal pathology of pulmonary arteries. Its clinical expression is not specific.

Case Presentation: An 8-years-old boy was hospitalized for an isolated prolonged fever with marked inflammatory state. No infectious symptoms were identified. Electrocardiogram showed a right branch block and negative T waves in V1-V3 leads. Transthoracic echocardiography revealed multiple right ventricular masses, associated with minimal pericardial effusion. These masses have various sizes and are lining right side of interventricular septum and pulmonary infundibulum without right ventricular outflow tract obstruction. Thoracic computerized tomography scan and cardiac magnetic resonance imaging confirmed that cardiac masses were multiples thrombi filling right ventricle and pulmonary artery. Thrombophilia panel assessment and eye fundus examination were normal. The patient was not a carrier of the *HLA B51* gene. Juvenile Behcet's disease was the final diagnostic. Treated by anticoagulant and corticotherapy, the clinical and ultrasound course of the patient was favorable. A 3-year follow up didn't show a recurrence of these thrombi.

**Conclusion:** Regression of thrombus under anticoagulant, of fever and inflammatory syndrome under corticosteroid therapy, is a good retrospective diagnostic criterion.

Keywords: Juvenile Behcet's disease, cardiovascular; thrombi.

Received: 28 October 2020 Accepted: 01 February 2021 Type of Article: CASE REPORT Specialty: Cardiology/Internal Medicine

Correspondence to: Ilyas El Kassimi

 ${}^*\text{Department of Internal Medicine, Mohammed V Military teaching Hospital, Mohammed V University, Rabat, Morocco.}\\$ 

Email: dr.elkassimiilyas@gmail.com

Full list of author information is available at the end of the article.

## **Background**

Behcet's disease (BD) is a systemic inflammatory disease primarily involving the oral and genital mucosa, skin, and eyes [1]. Pediatric onset is very rare. The onset is insidious with peak age in young adulthood (25-30 years), but also occasionally in children before the age of 16 years [2]. Cardiovascular involvement does not exceed 9% in the various pediatric series [2,3]. Thus, unusual presentations of arterial, venous, and cardiac thrombosis or arterial aneurysm formation should suggest BD as a possible diagnosis [2]. The purpose of this paper is to report an observation of juvenile BD and highlight pediatric spectrum of this disease and its cardiovascular symptoms.

## **Case Presentation**

An 8-years-old boy with no medical history was hospitalized for an isolated prolonged fever progressing for more than 1 month with marked inflammatory state (C-reactive protein at 135 mg/l and high and erythrocyte sedimentation rate at 75 mm). No infectious symptoms were identified. Physical examination was normal and did not find oral or genital aphthosis nor pseudofolliculitis lesions.

Electrocardiogram (ECG) showed a right branch block and negative T waves in V1-V3 leads (Figure 1).

Transthoracic echocardiography revealed multiple right ventricular masses, associated with minimal pericardial effusion. These masses have various shapes and size, the largest one is 35 mm long. They are lining right side of interventricular septum and pulmonary infundibulum

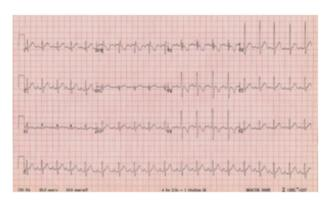

Figure 1. ECG recording right branch block and negative T waves from V1 to V3.

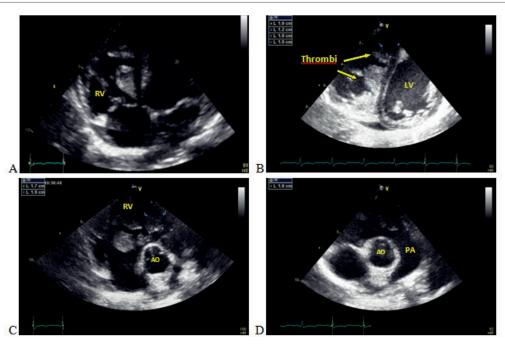

**Figure 2.** (A) Apical four-cavity view echocardiography visualizing different masses with various shapes and size within right ventricle. (B) Short axis view echocardiography showing an interventicular septum lined with masses. (C) Pulmonary artery infundibulum filled with rounded formations. (D) Non-dilated pulmonary artery trunk measuring 16 mm. RV = right ventricle; LV = left ventricle; PA = pulmonary artery; AO = aorta.

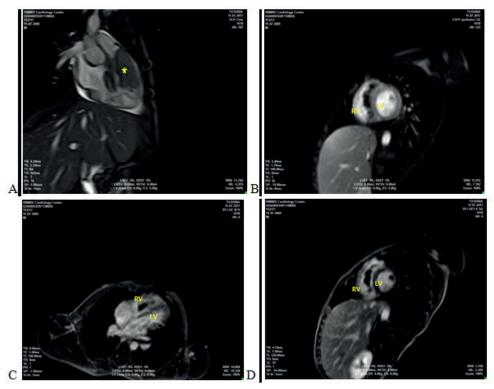

Figure 3. Cardiac MRI. (A) MRI Cine SSFP sequence, two right-chamber view visualizing multiple thrombi of the right ventricle and pulmonary artery. (B) gadolinium perfusion sequence showing no early enhancement of right ventricle thrombus. (C, D) MRI sequences of late enhancement in four-chamber view (C) and short axis (D), absence of late gadolinium enhancement of right ventricle mass attesting the diagnosis of intracardiac thrombus.  $\star =$  thrombus; RV = right ventricle; LV= left ventricle.

without right ventricular outflow tract obstruction, suggesting either tumors or constituted thrombi (Figure 2). Thoracic computerized tomography scan (CT scan) and cardiac magnetic resonance imaging (MRI) confirmed that cardiac masses were multiples thrombi filling right ventricle and pulmonary artery (Figure 3).

Thrombophilia panel assessment was normal; especially, no C and S protein deficiency, antiphospholipid, and antinuclear antibodies were negative. The patient was not a carrier of the human leukocyte antigen (*HLA*) *B51* gene and eye fundus examination was normal.

Table 1. International classifications criteria for BD [3]-Pediatric criteria for BD 2015.

ITEM	VALUE/ITEM	DESCRIPTION
Recurrent oral aphtosis	1	At least three attacks/year
Genital ulceration	1	Typically with scar
Skin involvement	1	Necrotic folliculitis, acneiform lesions, erythema nodosum
Ocular involvement	1	Anterior or posterior uveitis, retinal vasculitis
Neurological signs	1	With the exception of isolated headaches
Vascular signs	1	Venous thrombosis, arterial thrombosis, arterial aneurysm

Three of six items are required to classify a patient as having pediatric BD.

In the absence of a patent etiologic diagnosis of this extensive cardiac thrombosis, and due to the frequency of BD among the Maghreb Mediterranean population, diagnosis of angio-Behcet was highly presumed. Thereby, the patient was treated by anticoagulant and corticotherapy, heparin initially then relayed by vitamin K antagonist for 6 months associated to prednisone at a dose of 1 mg/kg/day in gradual decrease in addition to potassium and calcium supplementation. The clinical and ultrasound course was favorable. A 3-year follow-up did not show a recurrence of these thrombi.

#### **Discussion**

The definition of BD is difficult and relies only on clinical features. Koné-Paut et al. [4] recently published provisional classification criteria from the largest prospective cohort ever reported for BD in children (Table 1). This classification has been proposed for the main purpose of clinical research. Indeed, in children; the number of symptoms may be too few to apply any classification to a single patient. Therefore, in most cases; the diagnosis is made provisionally on the basis of physician's expertise [4]. The prevalence of BD in children is unknown but it is probably very low, as a range of 3.3%–26% of cases has been reported [5]. The time to diagnosis is long between 3 and 5 years taking into account the rarity of symptoms [2]. BD includes a vasculitis affecting all sizes of vessels but prominently the veins, and was recently classified as "variable" vasculitis [1]. Venous lesions are more common than arterial occlusions and arterial aneurysm. The main pathologic feature is an inflammation of the vessel wall leading to thrombus formation, and many patients may accumulate other associated factors of thrombophilia such as anticardiolipin antibodies and protein C deficiency [1]. Cardiac involvement is particularly rare, as it affects about 6% of the patients with BD [6]. Most common cardiac manifestations are pericarditis (29%), endocarditis (mainly aortic insufficiency) (25%), intracardiac thrombosis (29%), myocardial infarction (15%), endomyocardial fibrosis (8%), and left ventricular aneurysms (4%). Coronary artery aneurysms have also been described [7]. Male patients are predominantly affected. Intracardiac thrombosis mainly affects the right heart and is very often associated with other venous thromboses (pulmonary embolism in 60% of the cases), or pulmonary aneurysms [6]. Also, increased ventricular arrhythmias,

dispersion of ventricular repolarisation, and conduction defects have been described in BD [7]. Echocardiography is a useful non-invasive diagnostic tool for the detection of cardiac involvement in BD. Cardiac thrombosis is a rare finding of this disease. Therefore, differential diagnosis with intracardiac tumors is very difficult, justifying the use of cardiac MRI which has better specificity and sensitivity in cardiac thrombosis. It is a relevant technique for studying cardiac mass due to its high signal resolution. In particular, by looking for specific components in the lesion (fat), studying its mobility with cine MRI sequences, and analyzing its dynamic and late enhancement. CT scan offers a lower tissue contrast but because of its high spatial resolution, it is possible to better define the anatomical relationships of a lesion. These two examinations can thus be complementary [8]. In children, the treatment of BD follows the 2008 international recommendations [9]. However, none of these treatments have been currently approved. The use of anticoagulants in treating BD thromboses is still controversial and no studies have demonstrated their efficacy in comparison to immunosuppressive treatment [10]. Some authors did not recommend anticoagulating these patients, arguing the predominant role of inflammation in the genesis of lesions [9], the potential hemorrhagic risk in patients have associated aneurysmal affections (in particular pulmonary) and the supposed low emboligenic risk of venous thromboses due to their great adherence to the wall [9]. However, in the largest cohorts of patients with venous disease, the majority of patients were anticoagulated and hemorrhagic complications were very rare (2%) [11]. The course of BD is recurrent and unpredictable. In children, the disease remains often active with new symptoms appearing with time. In a cohort of 817 children and adults, the mortality rate was 5%, and death was associated with younger age, male sex, arterial involvement, and a high number of flares [12].

## **Conclusion**

Diagnosis of BD is difficult in children, especially in the absence of its primary criteria. Cardiac involvement during this disease is rare and underestimated. Thus, any discovery of an intracardiac mass in a child should evoke the diagnosis of cardiac thrombus and BD; therefore, its management must be as early as possible given the long duration of development.

## What is new?

Behcet's disease is a systemic vasculitis with unusual thrombosis, especially in children. Intracardiac localization is rare. The site of choice is the right ventricle. It may be isolated, but must necessarily seek other vascular attacks, especially pulmonary artery aneurysms. We report the case of juvenile BD revealed by thrombi within the right ventricle, diagnosed by multimodal imaging. Such patients are a diagnostic challenge. The purpose of this paper is to shed light on the disease, especially in its pediatric population and its cardiovascular symptoms.

## **List of Abbreviations**

BD Behcet's disease ECG Electrocardiogram

CT scan Thoracic computerized tomography scan

MRI: magnetic resonance imaging HLA human leukocyte antigen

RV right ventricle LV: left ventricle. PA pulmonary Artery

AO aorta

#### **Funding**

None.

#### **Conflict of interests**

The authors declare that there is no conflict of interest regarding the publication of this article.

#### **Consent for publication**

Written informed consent was obtained from the patient for publication of this case report and any accompanying images.

### **Ethical approval**

Ethical approval is not required at our institution for publishing a case report in a medical journal.

#### **Author details**

Meriem Boumaaz<sup>1</sup>, Iliyasse Asfalou<sup>1</sup>, Ilyas El Kassimi<sup>2</sup>, Maha Raissouni<sup>1</sup>, Aatif Benyass<sup>1</sup>, Elmehdi Zbir<sup>1</sup>

- 1. Department of Cardiology, Mohammed V Military Teaching Hospital, Mohammed V University, Rabat, Morocco
- 2. Department of Internal Medicine, Mohammed V Military Teaching Hospital, Mohammed V University, Rabat, Morocco

# References

 Jennette JC, Falk RJ, Bacon PA, Basu N, Cid MC, Ferrario F, et al. 2012 revised International chapel hill consensus conference nomenclature of vasculitides. Arthritis Rheum. 2013;65(1):1–11. https://doi.org/10.1002/art.37715

- Karincaoglu Y, Borlu M, Toker SC, Akman A, Onder M, Gunasti S, et al. Demographic and clinical properties of juvenile-onset Behçet's disease: a controlled multicenter study. J Am Acad Dermatol. 2008;58(4):579–84. https:// doi.org/10.1016/j.jaad.2007.10.452
- James DG, Thomson A. Recognition of the diverse cardiovascular manifestation in Behcet's disease. Am Heart J. 1982;103(3):457–8. https://doi.org/10.1016/ 0002-8703(82)90298-8
- Koné-Paut I, Shahram F, Darce-Bello M, Cantarini L, Cimaz R, Gattorno M, el al. Consensus classification criteria for paediatric Behçet's disease from a prospective observational cohort: PEDBD. Ann Rheum Dis. 2016;75(6):958–64. https://doi.org/10.1136/annrheumdis-2015-208491
- Atmaca L, Boyvat A, Yalçındağ FN, Atmaca-Sonmez P, Gurler A. Behçet disease in children. Ocul Immunol Inflamm. 2011;19(2):103–7. https://doi.org/10.3109/09 273948.2011.555592
- Desbois AC, Wechsler B, Cluzel P, Helft G, Boutin D, Piette JC, et al. Atteintes cardiovasculaires de la maladie de Behçet [Cardiovascular involvement in Behçet's disease]. Rev Med Interne. 2014;35(2):103–11. https://doi. org/10.1016/j.revmed.2013.12.002
- Wechsler B, Du LT, Kieffer E. Manifestations cardio-vasculaires de la maladie de Behçet [Cardiovascular manifestations of Behçet's disease]. Ann Med Interne (Paris). 1999;150(7):542–54.
- Deux JF, Bruguière E, Pigneur F, You K, Luciani A, Kobeiter H, et al. Masse et thrombus cardiaques en imagerie en coupe [Cardiac mass and thrombi in sectional imaging].
  J Radiol. 2009;90(10):1480. https://doi.org/10.1016/S0221-0363(09)75793-2
- Wechsler B, Lê Thi Huong DB, Saadoun D. Maladie de Behçet et recommandations de l'EULAR: médecine fondée sur les preuves ou sur l'expérience clinique [EULAR recommendations for the management of Behcet's disease: evidence-based or experience-based medicine]. Rev Med Interne. 2009;30(11):939–41. https://doi.org/10.1016/j. revmed.2009.09.002
- Tayer-Shifman OE, Seyahi E, Nowatzky J, Ben-Chetrit E. Major vessel thrombosis in Behçet's disease: the dilemma of anticoagulant therapy - the approach of rheumatologists from different countries. Clin Exp Rheumatol. 2012;30(5):735–40.
- Mehta P, Laffan M, Haskard DO. Thrombosis and Behçet's syndrome in non-endemic regions. Rheumatology (Oxford). 2010;49(11):2003–4. https://doi.org/10.1093/ rheumatology/keq090
- 12. Saadoun D, Wechsler B, Desseaux K, Le Thi HD, Amoura Z, Resche-Rigon M, et al. Mortality in Behcet's disease. Arthritis Rheum. 2010;62:2806–12. https://doi.org/10.1002/art.27568

### Summary of the case

1	Patient (gender, age)	Male, 8-year-old	
2	Final diagnosis	BD	
3	Symptoms	Fever, multiple thrombi of right ventricle and pulmonary artery	
4	Medications	Anticoagulants and corticosteroids	
5	Clinical procedure	procedure Heparin initially then relayed by vitamin K antagonist for 6 months associated to prednisone at a dose of 1 mg/kg/day in gradual decrease	
6	Specialty	Cardiology/internal medicine	