A case report on how not to miss Kaposiform hemangioendothelioma in neonates

Yin Cheng Hew1*, Norliza Othman2

European Journal of Medical Case Reports

Volume 4(11):371–375
© EJMCR. https://www.ejmcr.com/
Reprints and permissions:
https://www.discoverpublish.com/
https://doi.org/10.24911/ejmcr/
173-1562217480

ABSTRACT

Background: Kaposiform hemangioendothelioma (KH) is an uncommon tumor in infants and children. The typical clinical presentations include ill-demarcated, red to purple, indurated plaque and are frequently complicated by the Kasabach-Merritt phenomenon (KMP), a condition of severe thrombocytopenia and consumptive coagulopathy. It might be misdiagnosed as infantile hemangioma at birth, leading to a delay in delivering optimal treatment. Therefore, imaging differential diagnosis of KH should be included in pediatric patients presented with atypical vascular lesion for timely management.

Case Presentation: We present a case of a 2-month-old male child, born with right lower limb hypertrophy and bluish discoloration, initially diagnosed as a hemangioma. Magnetic resonance imaging diagnosis was suggestive of KH complicated with KMP in correlating with clinical history. Therefore, optimal treatment is possible at a time if correct diagnosis is made early.

Conclusion: KH should be retained as one of the differential diagnoses in pediatric patients presenting with vascular tumor. Imaging could help in reaching the diagnosis without invasive surgical interventions in order to initiate proper treatment.

Keywords: Kaposiform hemangioendothelioma, Kasabach-Merritt phenomenon, vascular tumor.

Received: 23 December 2019

Accepted: 24 September 2020

Type of Article: CASE REPORT

Specialty: Radiology

Funding: None.

Declaration of conflicting interests: The authors declare that there is no conflict of interest regarding the publication of this article.

Correspondence to: Yin Cheng Hew

*Radiologist, Department of Radiology, Sultanah Aminah Hospital, Johor Bahru, Malaysia. Jalan Persiaran Abu Bakar Sultan, Johor Bahru, Johor, Malaysia

Email: hewycc@gmail.com

Full list of author information is available at the end of the article.

Background

Kaposiform hemangioendothelioma (KH) is a rare locally aggressive vascular tumor that commonly affects infants and adolescents [1]. Kasabach-Merritt phenomenon is known to be associated with KH [2]. The first case of Kasabach-Merritt syndrome with the constellation of thrombocytopenia and cavernous hemangioma was described by Kasabach and Merritt [3]. The diagnosis of Kasabach-Merritt syndrome is based on the association between a vascular lesion, thrombocytopenia, consumptive coagulopathy, and microangiopathic hemolytic anemia. The pathophysiology is believed to be due to platelet destruction by the intravascular coagulation within the tumor [4]. Magnetic resonance imaging (MRI) is a helpful tool in this field. In our case, the diagnosis of KH was made by radiological findings in MRI with a clinical correlation.

Case Presentation

A 2-month-old male child presented as a casualty with rapid breathing and interrupted feeding for 2 weeks. There was no history of documented fever, trauma, or foreign body ingestion. He was delivered via spontaneous vaginal delivery to non-consanguineous parents. He was diagnosed to have right lower limb and right scrotal hemangioma since birth. The abdomen was distended with hemihypertrophy of the right lower limb (Figure 1). Bruises along

the right side of the abdomen and right lower limb were noted to be worsened in parallel with his illness. Blood investigations in the casualty showed severe uncompensated coagulopathy: hemoglobin = 2.7g/dl, platelets = $64 \times 10^9/l$ (normal $150-450 \times 10^9/l$), prothrombin time = 18.7 seconds (normal: 10.0-14.2), activated partial thromboplastin time = 41.1 seconds (normal 28.1-42.9), and INR = 1.72. Physical examination noted violaceous discoloration of the abdomen and right leg with dilated vessels visible in his abdominal wall. Biopsy was deferred due to his critical status and coagulopathy. The patient received several packed-cell and platelet transfusions but without successful increment of the cell counts significantly. The hemoglobin level raised up to 5.1g/dl, but the platelet count drastically dropped to $3 \times 10^9/l$ 4 days later.

Radiography showed diffuse opacity in the subcutaneous tissues of the right side of the abdomen and right lower limb (Figure 2). Ultrasound abdomen showed multiple cystic lesions in the pelvis with bilateral mild hydronephrosis. Otherwise, there was no focal lesion in the liver, spleen, and both kidneys. The differential diagnosis of Kasabach-Merrit syndrome was raised in view of underlying cutaneous hemangioma with concurrent coagulopathy. MRI of the brain, abdomen, and right lower limb was carried out to obtain better resolutions of the mass and information regarding its vascularization. MRI

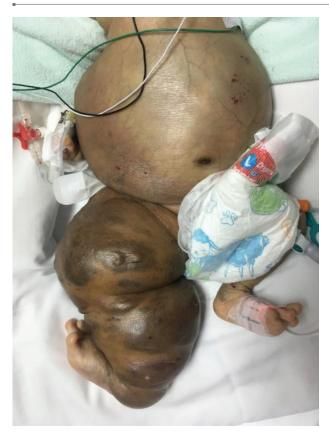

Figure 1. Violaceous discoloration, purpura, and woody induration of the abdomen and right lower limb at presentation.

revealed a large right-sided mass with ill-defined borders that permeated through the surrounding fat tissues extending from the right side of the trunk to the right lower limb, consistent with a Kaposiform hemangioendothelioma (Figures 3 and 4). These lesions were heterogeneously hyperintense on T2-weighted images and isointense on T1-weighted images, compared with the skeletal muscle. There were multiple cystic structures in the pelvis causing compression of the ureters resulting in bilateral mild hydronephrosis (Figure 5). The diagnosis was then rectified to Kasabach-Merritt syndrome (KMS) with the constellation of thrombocytopenia, consumptive coagulopathy, and KH.

His hospitalization was complicated with blood stream infections in which the blood culture grew *Morganella morganii* that further suspended the initiation of chemotherapy. He was treated with IV antibiotics and blood transfusions. The patient was referred to a higher specialized center for further evaluation by the pediatric dermatologist, who agreed with the plan of management. His condition deteriorated with time and sadly he succumbed to the illness after a month in the hospital despite the continuous supportive treatment.

Discussion

Kaposiform hemangioendothelioma is a rare vascular neoplasm that is of endothelium-derived spindle cell

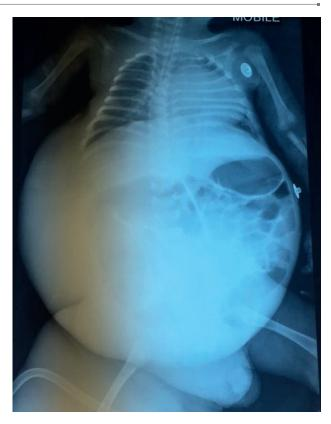

Figure 2. Extensive soft tissue swelling of the right trunk and right proximal thigh.

origin and is seen predominantly in the pediatric age group. The incidence is estimated to be 0.07/1000,000 children per year [5]. It is usually locally aggressive and rarely demonstrates a metastatic potential [1]. It was first described by Zukerbert et al. [6] in 1993. KH tends to be a locally aggressive tumor that may involve superficial or deep soft tissues [4]. Majority of the cases (75%) present as cutaneous lesions of trunk and extremities, followed by retroperitoneal involvement (18%) [2,7]. The limbs, retroperitoneal and mediastinal lesions are generally related to KMS and lymphangiomatosis [8]. Lesions in the extremities and the retroperitoneum are more likely to be associated with Kasabach-Merritt phenomenon (KMP). The association between rapidly enlarging capillary hemangioma and thrombocytopenic purpura was first reported by Haig Haigouni Kasabach and Katharine Krom Merritt in 1940 [3]. The combination of vascular tumor (that can be found in cutaneous plane, retroperitoneum, mediastinum, pelvis, visceral organs, and mesentery), thrombocytopenia, and consumptive coagulopathy is well recognized in KMS or KMP [4]. KMS is complicated with a variety of vascular tumors and KH is a vascular tumor known to cause KMS according to the International Society for the Study of Vascular Anomalies [9]. KMS should be at the top of the list with the presence of unexplained thrombocytopenia and consumptive coagulopathy. Common presenting features include purpura, edema, induration, and ecchymotic margin as seen in our case [10]. The incidence

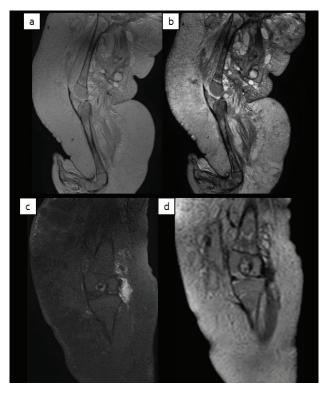

Figure 3. (a) Sagittal T2WI, (b) sagittal PD, (c) coronal T1WI, and (d) coronal T1WI post-contrast. MRI of right thigh demonstrate ill-defined minimally enhancing infiltrative large T2WI hyperintense and T1WI hypointense lesions involving the subcutaneous layer of the thigh associated with dermal and subcutaneous thickening and infiltration. Extension into the adjacent muscles with edema is also noted and suggestive of KH.

of KMS in patients with KH is 70% [5]. Generally, the overall mortality rate ranges from 12% to 30% [2]. This is commonly caused by catastrophic bleeding related to disseminated intravascular coagulation, local infiltration of the vital organs, high output cardiac failure, multiorgan failure, or septicemia [10]. Our case was diagnosed to be infantile hemangioma in the beginning as the infant was born with right lower limb swelling and skin discoloration without noticing the derangement of the blood parameters. A malignant vascular tumor cannot be suggested until further imaging follow-up is carried out. The rapid progression of right lower limb swelling associated with multifocal bruises led to the consideration of a more aggressive tumor than hemangioma. Thrombocytopenia, derangement of the coagulation profile, and the presence of vascular tumor from radiological evaluation eventually led to the diagnosis of KMS secondary to KH in this case. Imaging evaluation is useful in establishing the diagnosis and in determining the extent of involvement. It also plays an important role in monitoring the treatment response. Ultrasound imaging is fundamental in delineating and characterizing a vascular lesion in the pediatric group [11]. However, due to its intrinsic limitation for instance, to clearly define the extension of a deep lesion as present in this case, MRI is particularly valuable to further evaluate the lesion. Angiography is useful in mapping the feeding

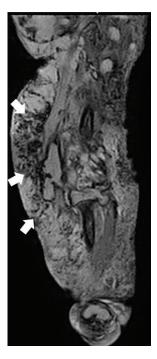

Figure 4. Sagittal GRE sequence demonstrating multiple engorged vessels (white arrows) in the periphery of the lesion in the right lower limb.

vessels when embolization is planned. Sarkar et al. [2] described KH as a lesion that was poorly defined, involving multiple tissue planes and associated with cutaneous thickening and edema in MRI. The feeding and draining vessels are relatively small and infrequent in comparison with common hemangioma. Biopsy of the lesion confirms diagnosis and aids in planning the type and duration of chemotherapy. KH is congenital in majority of the cases, while infantile hemangioma is not fully developed at birth [12,13]. Hemangioma is usually not yet visualized at birth but rapidly progresses in the first week. Our patient was noted to have right lower limb abnormality at birth, whereby the possibility of a more sinister diagnosis needs to be considered than a benign condition like hemangioma. In contrast to infantile hemangioma, which has a tendency to regress spontaneously, KH results in higher mortality and morbidity due to its local invasive behavior. KH usually presents as an infiltrating soft tissue lesion with associated violet skin discoloration in contradistinction to infantile hemangioma that tends not to penetrate into the adjacent structures (14). As in this case, imaging could be the key factor to make the diagnosis right from the beginning. By and large, ultrasonogram shows a well-demarcated high-flow lesion with possible shunting in infantile hemangioma [14]. In studies by Young et al. [15], all KHs are ill-delineated, heterogeneous in echotexture, and predominantly hyperechoic in ultrasound. 57% of the cases were noted to be marked hypervascular mass, whereas the rest showed mild increment in vascularity. Most of the infantile hemangiomas manifest as well-defined, marked T2-hyperintense lesions with homogeneous enhancement

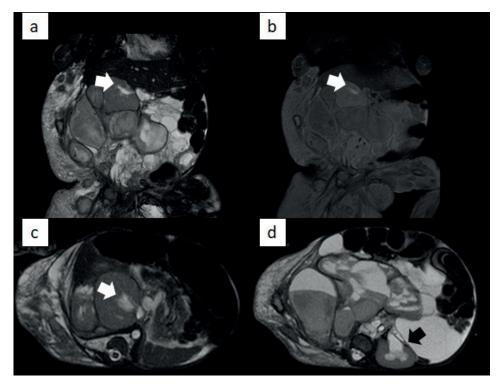

Figure 5. (a) Coronal BTFE, (b) coronal T1W FS post-contrast, (c, d) axial BTFE MRI of the abdomen. Multiple cystic lesions exhibiting heterogeneous signal intensity and minimal enhancement with extensive subcutaneous thickening and edema. Mass effecting the ureters resulting in hydronephrosis (white arrow: right kidney and black arrow: left kidney) is also noted.

and without local invasion [16]. Young et al. [15] reported that the majority of the KH masses are relatively large, with a mean maximum diameter of 8.6 cm. Our case showed that the lesion is extensive involving the entire right lower limb and occupying almost the whole abdomen with local infiltration, which is quite characteristic of KH. Besides, it has poorly delineated borders extending into the contiguous subcutaneous tissue and muscle layers. KHs exhibited a heterogeneous enhancement in all cases reported by Young et al. [15]. However, we have not found this distinction (contrast enhancement) to be helpful in our decision-making as the lesion did not demonstrate significant enhancement. The outcome of KH is influenced by the characteristics of the tumor, timing of the diagnosis, and commencement of proper treatment [17]. The mainstay of treatment is to involute the tumor in alleviating the life-threatening coagulopathy [18]. Surgical excision remains as the curative treatment but most lesions are not feasible to this option. High-dose systemic corticosteroids are the first line of treatment. However, poor response to the drug was reported and rapid relapse had occurred after the treatment was withdrawn [12]. Also, inevitable adverse effects following high-dose steroids are well recognized. Recombinant interferon α (both 2a and 2b) has been tried with variable results in cases of steroid-resistant vascular tumor [19]. Some alternative therapies, like cryotherapy and laser therapy, are limited to relatively small and superficial tumors. Radiation and chemotherapeutic

agents, such as vincristine and actinomycin, are other modalities of treatment. Only supportive treatment was given to our patient as the infection was limiting. Surgical intervention was impossible with coagulopathy. In conclusion, KH is a rare extremity and retroperitoneal tumor and may easily be overlooked as hemangioma on initial assessment. When evaluating a pediatric patient with vascular tumor and coagulopathy, its association with KMS should always be borne in mind so that aggressive and optimal treatment can be delivered on time with early diagnosis. The clinical, imaging, and pathologic features of KH are different from those of infantile hemangioma. Imaging plays an important role in helping to establish the diagnosis if pathological diagnosis is not feasible. In reference to most of the clinical studies, the use of medical treatment is rather encouraging but the patients have to be monitored for the complications.

What is new?

The diagnosis of Kaposiform hemangioendothelioma is confirmed by histopathology. However, imaging is the way that will lead to precise diagnosis in case biopsy is infeasible. MRI helps to establish the diagnosis in our case that was misdiagnosed as hemangioma in the beginning.

Acknowledgment

The authors would like to thank the parents of the boy described for allowing us to share his details.

Consent for publication

Written consent had been obtained from the parents for the publication of this case.

Ethical approval

Not Applicable.

Author details

Yin Cheng Hew¹, Norliza Othman²

- Department of Radiology, Hospital Sultanah Aminah Johor Bahru, Jalan Persiaran Abu Bakar Sultan, Johor Bahru, Johor, Malaysia
- Department of Radiology, Hospital Sultanah Aminah Johor Bahru, Jalan Persiaran Abu Bakar Sultan, Johor Bahru, Johor, Malaysia

References

- Beaubien ER, Ball NJ, Storwick GS. Kaposiform hemangioendothelioma: a locally aggressive vascular tumor.
 J Am Acad Dermatol. 1998;(38):799–802. https://doi. org/10.1016/S0190-9622(98)70461-X
- Sarkar M, Burrows P, Kozakewich H, JB M. Thrombocytopenic coagulopathy (Kasabach Merritt phenomenon) is associated with Kaposiform hemangioendothelioma and not with common infantile haemangioma. Plast Reconstr Surg. 1997;(100(6):1377–86. https:// doi.org/10.1097/00006534-199711000-00001
- 3. Kasabach H, Katharine M. Capillary hemangioma with extensive purpura: report of a case. Am J Dis Child. 1940;(59):1063–70. https://doi.org/10.1001/archpedi.1940.01990160135009
- 4. Hall G. Kasabach-Merritt syndrome: pathogenesis and management. Br J Haematol. 2001;(112):851–62. https://doi.org/10.1046/j.1365-2141.2001.02453.x
- Croteau SE, Liang MG, Kozakewich HP, Alomari AI, Fishman SJ, Mulliken JB, et al. Kaposiform hemangioendothelioma: atypical features and risks of Kasabach-Merritt Phenomenon in 107 referrals. J Pediatr [Internet]. 2013;162(1):142–7. Available from: https://doi. org/10.1016/j.jpeds.2012.06.044
- Zukerbert L, Nickoloff B, Weiss S. Kaposiform hemangioendothelioma of infancy and childhood. An aggressive neoplasm associated with Kasabach-Merritt syndrome nd lymphangiomatosis. Am J Surg Pathol. 1993;(17):321–8. https://doi.org/10.1097/00000478-199304000-00001
- 7. Mac-Moune Lai F, To K, Chooi P. Kaposiform Hemangioendothelioma: five patients with cutaneous lesion and long follow-up. Mod Pathol. 2001;(14):1087–92. https://doi.org/10.1038/modpathol.3880441

- Enjolras O, Muliken J. Vascular tumors and vascular malformations (new issues). Adv Dermatol. 1997;(13):375–423.
- Wassef M, Blei F, Adams D, Alomari A, Baselga E. Vascular anomalies classification: recommendations from the international society for the study of vascular anomalies. 2015;136(1):e203–14. https://doi.org/10.1542/ peds.2014-3673
- Maguiness S, Guenther L. Kasabach-Merritt syndrome. J Cutan Med Surg. 2002;(6):335–9. https://doi.org/10.1177/120347540200600405
- Abernethy LJ. Classification and imaging of vascular malformations in children. Eur J Radiol. 2003;13:2483–97. https://doi.org/10.1007/s00330-002-1773-8
- Moore BJ, Lee M, Garzon M, Soffer S, Kim E, Saouaf R, et al. Effective therapy of a vascular tumor of infancy with vincristine. J Pediatr Surg. 2001;(36):1273–6. https://doi. org/10.1053/jpsu.2001.25793
- Ernemann U, Kramer U, Miller S, Bisdas S, Rebmann H, Breuninger H, et al. Current concepts in the classification, diagnosis and treatment of vascular anomalies. 2010;75(1):2–11. https://doi.org/10.1016/j.eirad.2010.04.009
- Darrow DH, Greene AK, Mancini AJ, Nopper AJ. Diagnosis and management of infantile hemangioma.
 2015;136(4):e1060–104. https://doi.org/10.1542/peds.2015-2485
- 15. Jin Ryu Y, Hun Choi Y, Cheon J, Sun Kim W, Kim I, Ji Eun P, et al. Imaging findings of Kaposiform Hemangioendothelioma in children. Eur J Radiol [Internet]. 2017;86:198–205. Available from: https://doi.org/10.1016/j.ejrad.2016.11.015
- Behr GG, Johnson C. Vascular Anomalies: hemangiomas and beyond – part 1, fast-flow lesions. Am J Roentgenol. 2013;(February):414–22. https://doi.org/10.2214/ AJR.11.7852
- Enjolras O, Mulliken JB, Wassef M. Residual lesions after Kasabach-Merritt phenomenon in 41 patients. J Am Acad Dermatol. 2000;42:225–35. https://doi.org/10.1016/ S0190-9622(00)90130-0
- Jahnel J, Lackner H, Reiterer F, Urlesberger B, Irban C. Kaposiform Hemangioendothelioma with Kasabach-Merritt Phenomenon: from vincristine to sirolimus. Klin Padiatr. 2012;(224):395–7. https://doi. org/10.1055/s-0032-1323823
- Wananukul S, Nuchprayoon I, Seksarn P. Treatment of Kasabach - Merritt syndrome: a stepwise regimen of prednisolone, dipyridamole , and interferon. Int J Dermatol. 2003;(42):741–8. https://doi. org/10.1046/j.1365-4362.2003.01796.x

Summary of the case

1	Patient (gender, age)	A 2-month-old male child was diagnosed with Kaposiform hemangioendothelioma (KH) complicated by the Kasabach-Merritt phenomenon (KMP).
2	Final diagnosis	He was born with right lower limb hypertrophy with bluish discoloration presented to casualty with rapid breathing and interrupted feeding for 2 weeks.
3	Symptoms	His hospitalization was complicated with blood stream infections thus he was treated with IV antibiotics and blood transfusions.
4	Medications	Surgical intervention or excision was not carried out as patient in severe coagulopathy.
5	Clinical procedure	His condition deteriorated with time and he succumbed to the illness after a month in the hospital despite the continuous supportive treatment.
6	Specialty	paediatric dermatology